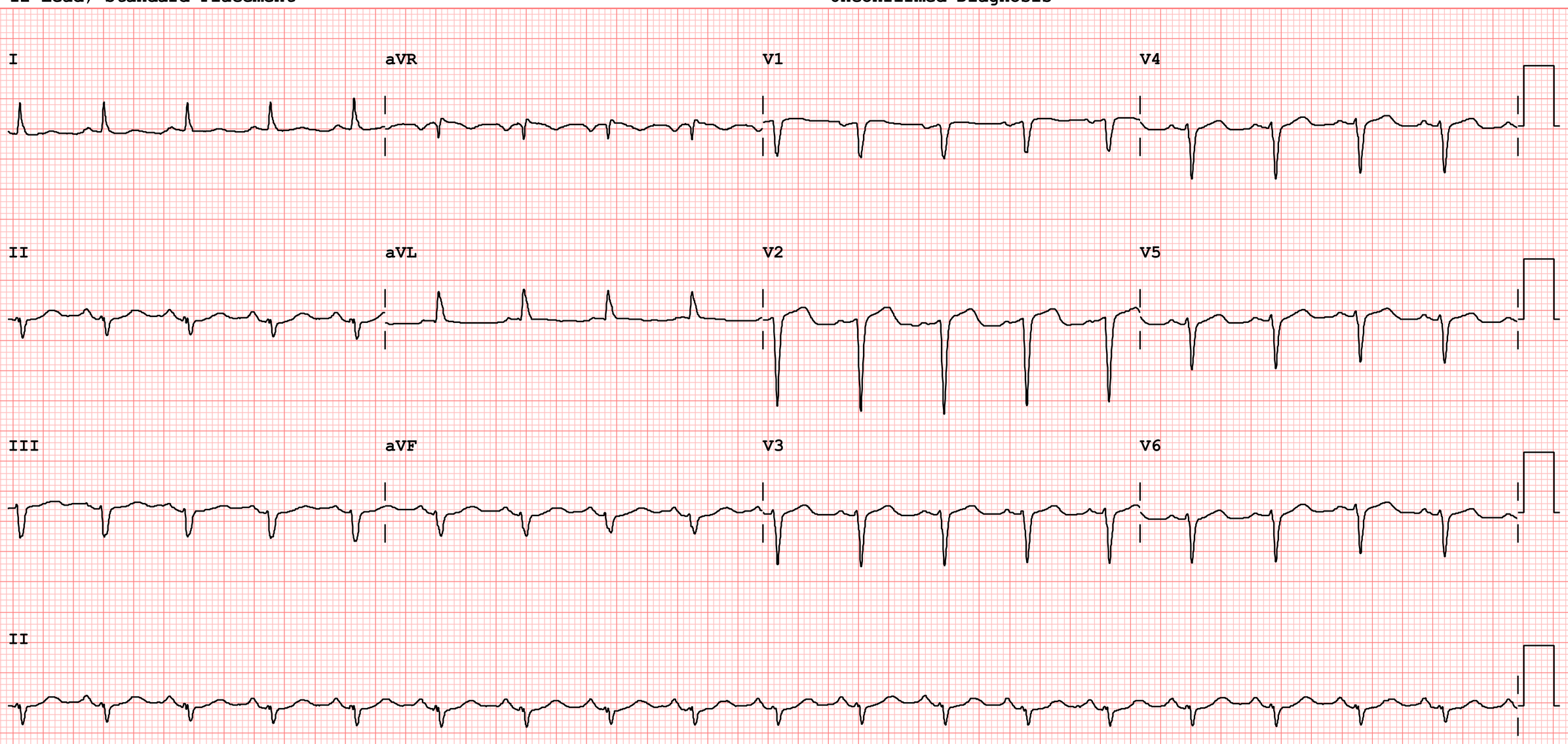
KAPARABOINA VENKATESH 25/11/2021 10:50:56

45 Years Male SRINIVASA HEART CENTRE,HNK,WGL.

Rate	108	. SINUS TACHYCARDIA.....rate> 99
RR	556	. INFERIOR INFARCT, OLD.....Q >35mS, II III aVF
PR	139	. PROBABLE ANTEROSEPTAL INFARCT, OLD.....Q >30mS & abn ST-T, V1-V2
QRSD	85	
QT	313	
QTcB	420	
QTcF	381	
--AXIS--		
P	61	
QRS	-49	
T	65	

- ABNORMAL ECG -

12 Lead; Standard Placement Unconfirmed Diagnosis



Device: Speed: 25 mm/sec Limb: 10 mm/mV Chest: 10.0 mm/mV F 60~ 0.15-150 Hz 100B CL P?